

Případ č. 678

Iva Zambo

I. PAÚ FN u sv. Anny v Brně

Klinické údaje

- x žena, 64 let
- x pomalu rostoucí rezistence při kotníku LDK
- x v anamnéze trauma před 18 lety

x nyní růstová progn... t...

x klinicky: ... 12 cm
... vaskularizace

susp. malignita

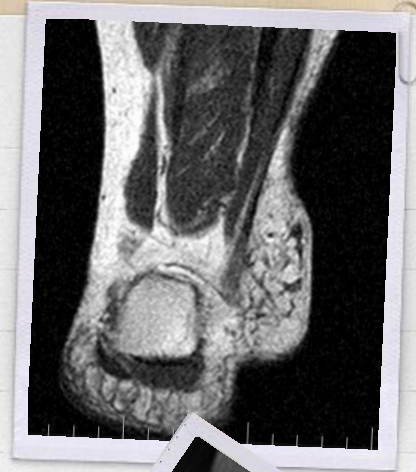

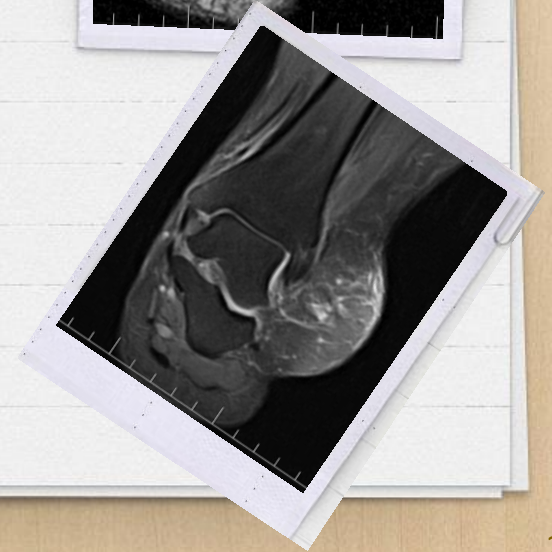

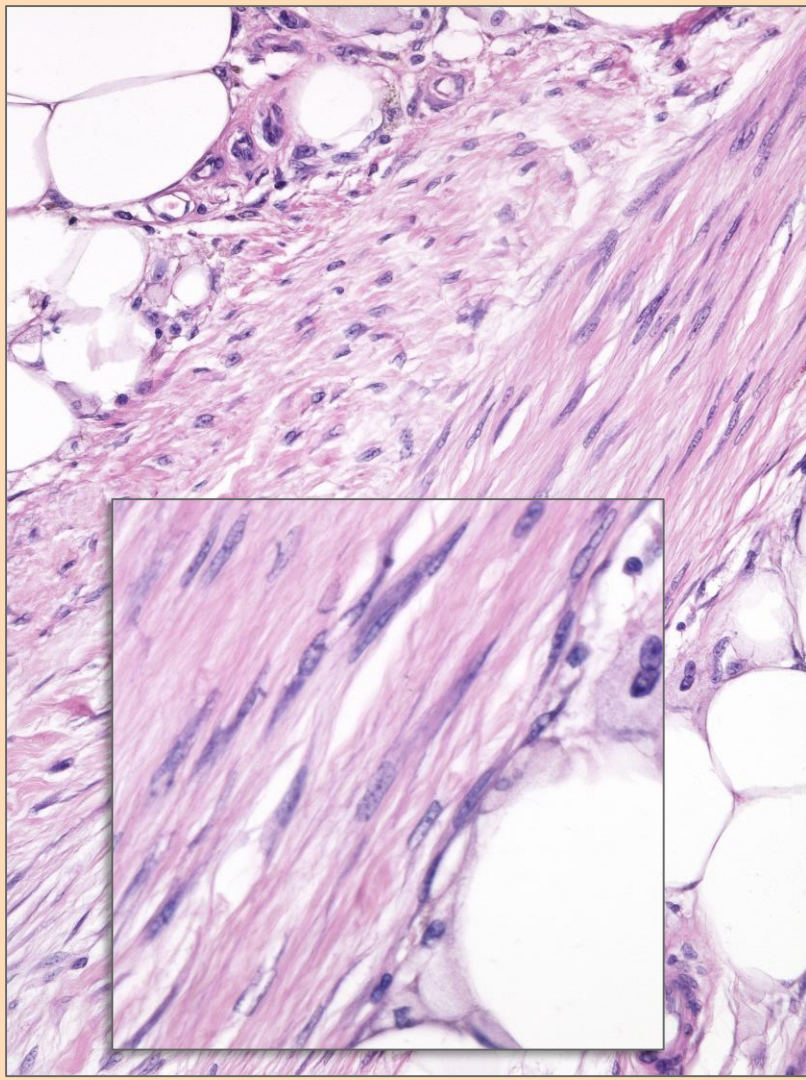

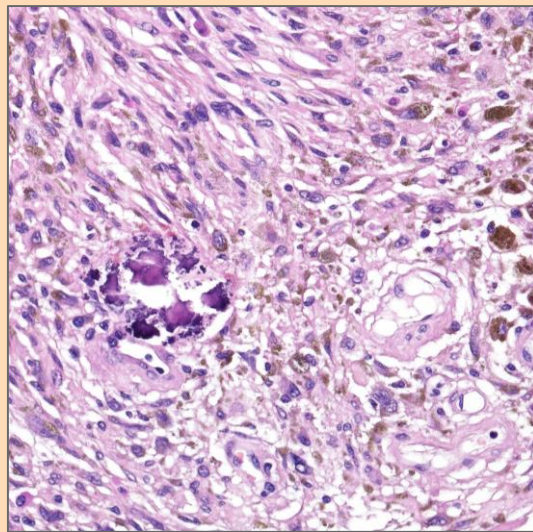

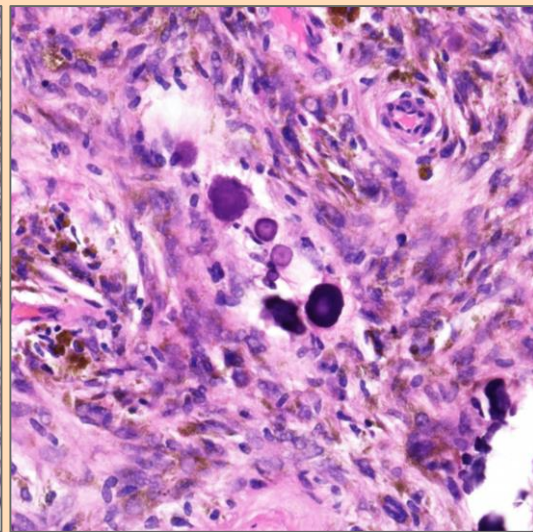

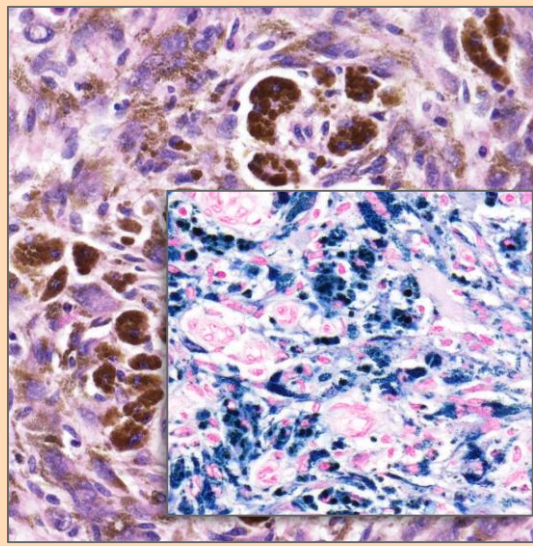

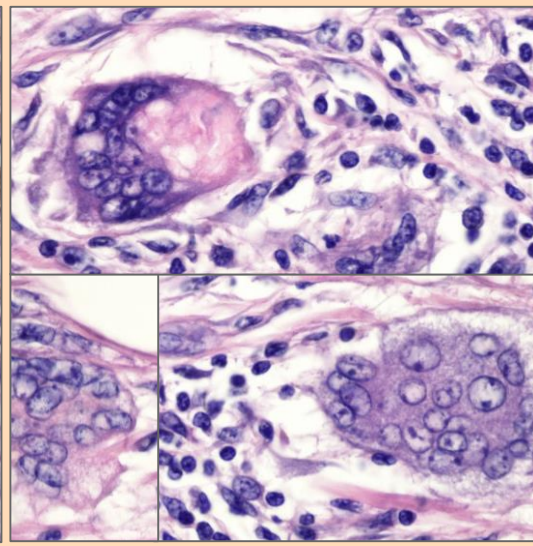

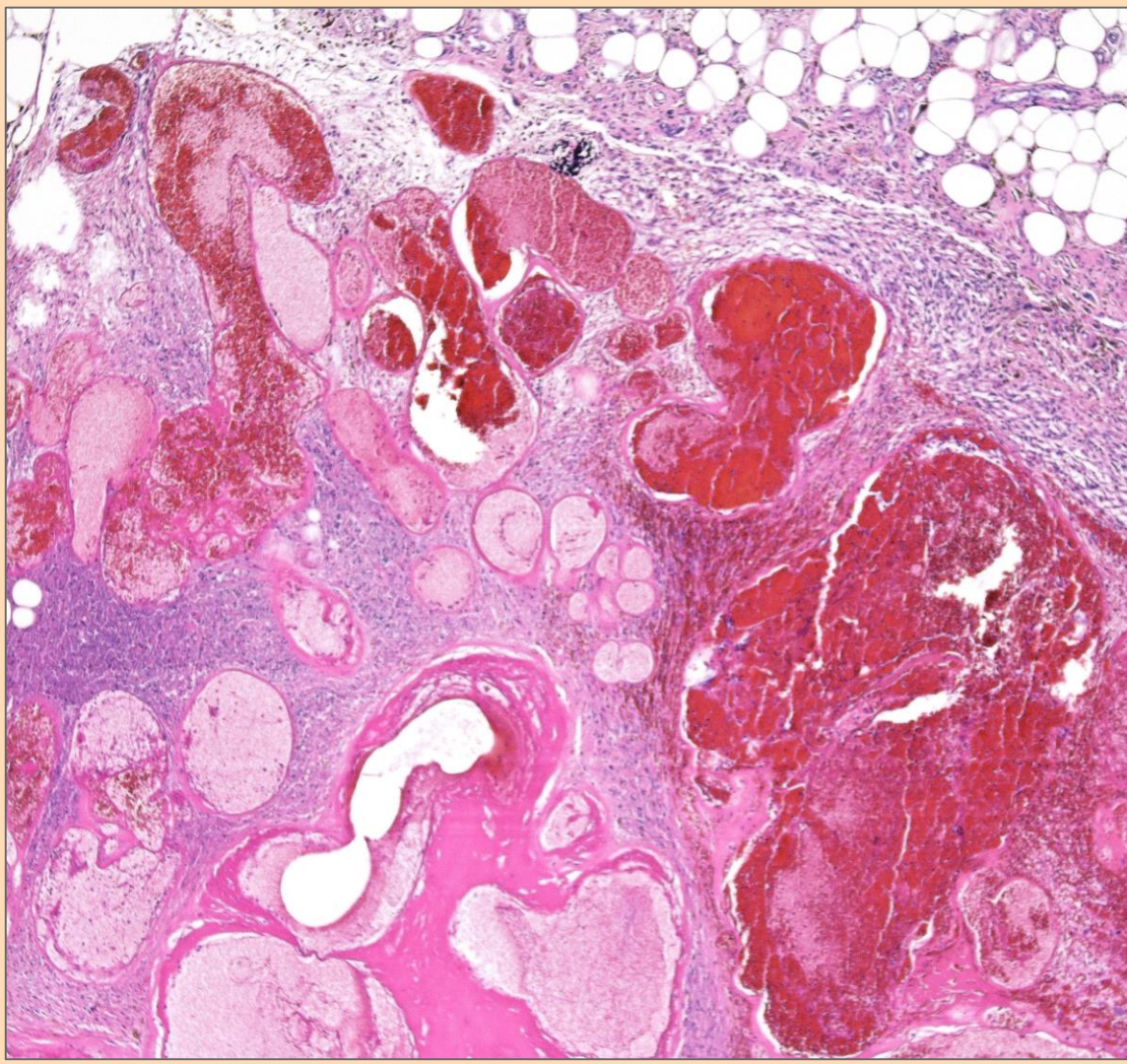

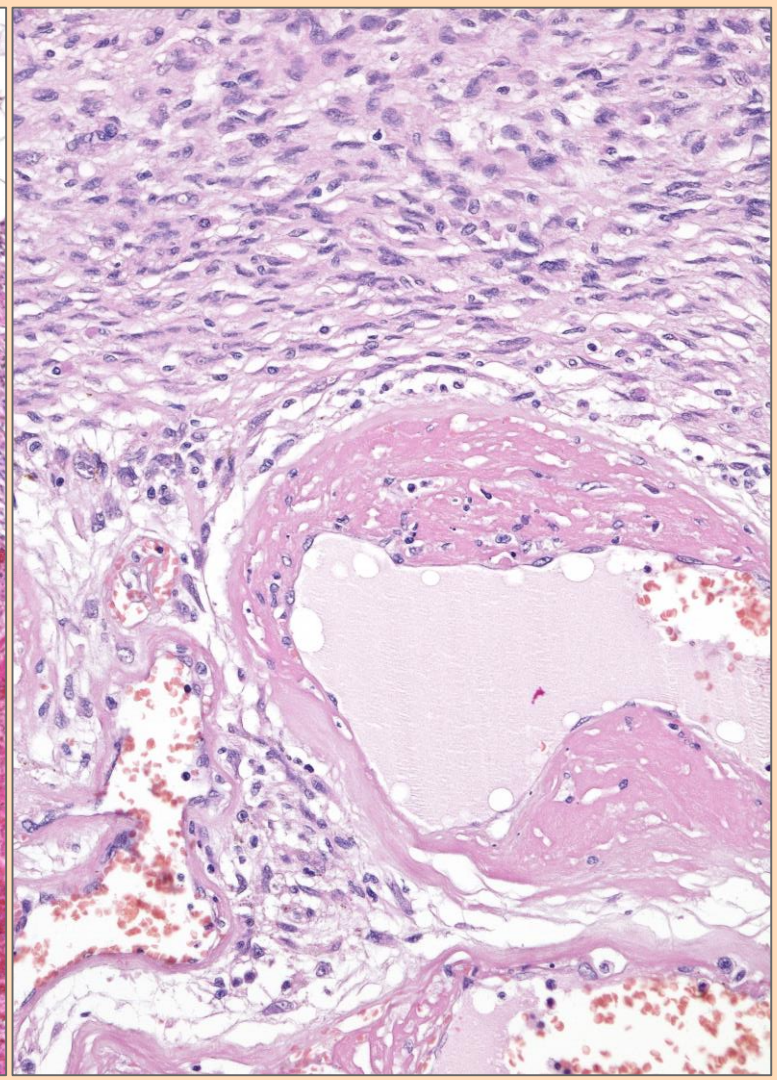

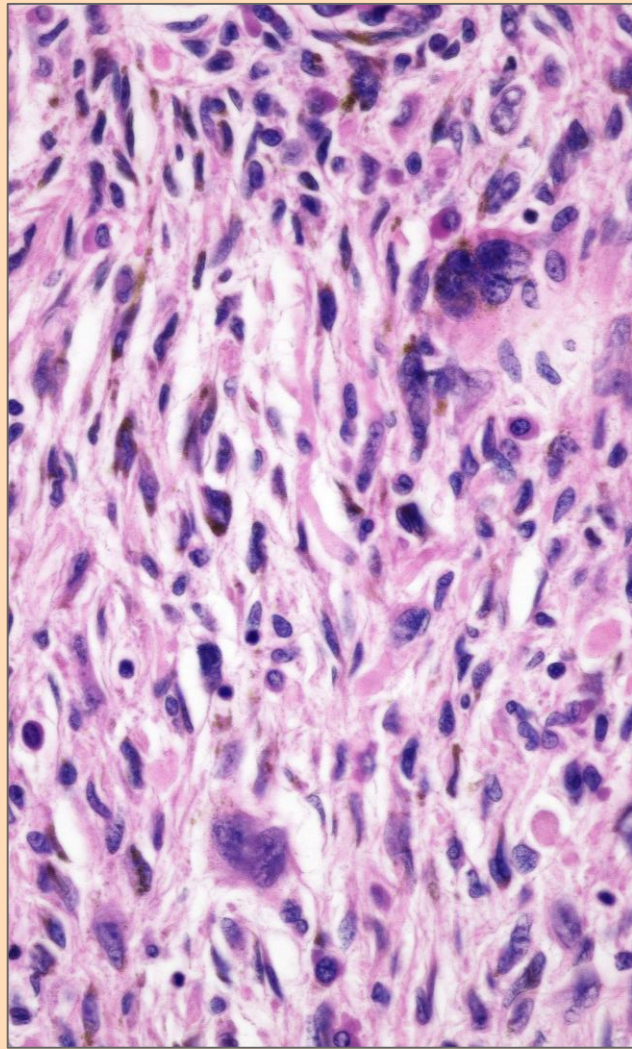

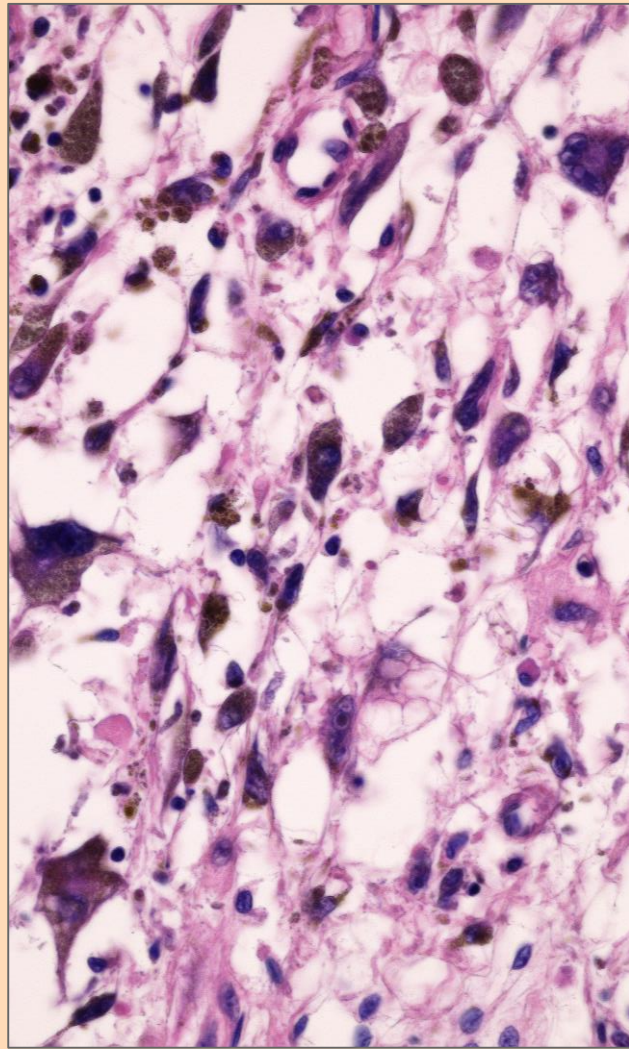

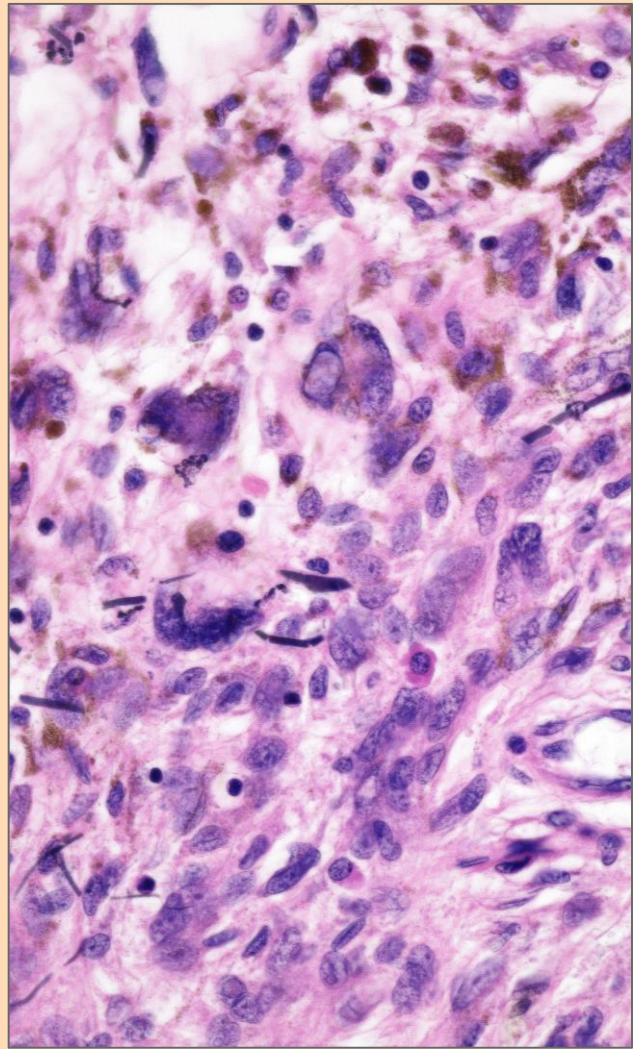

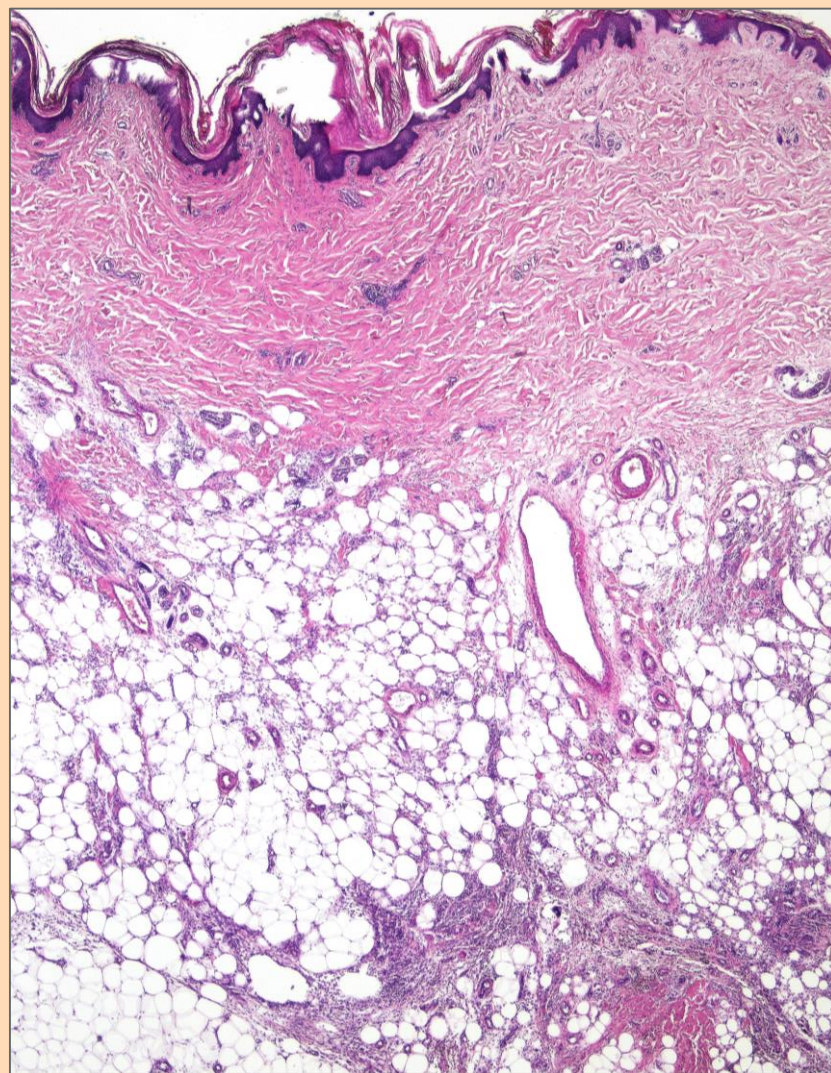

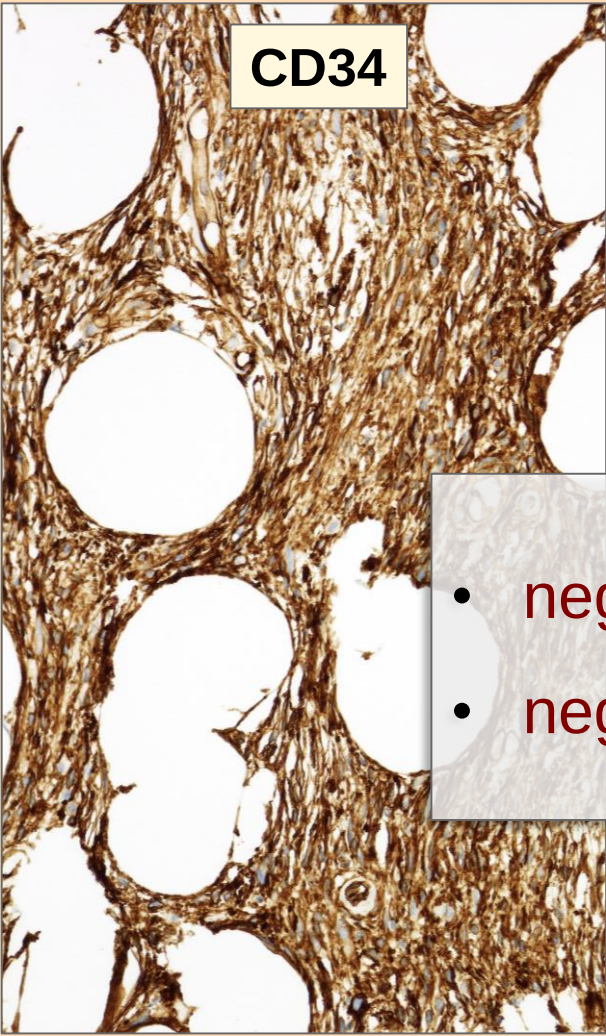

CD34

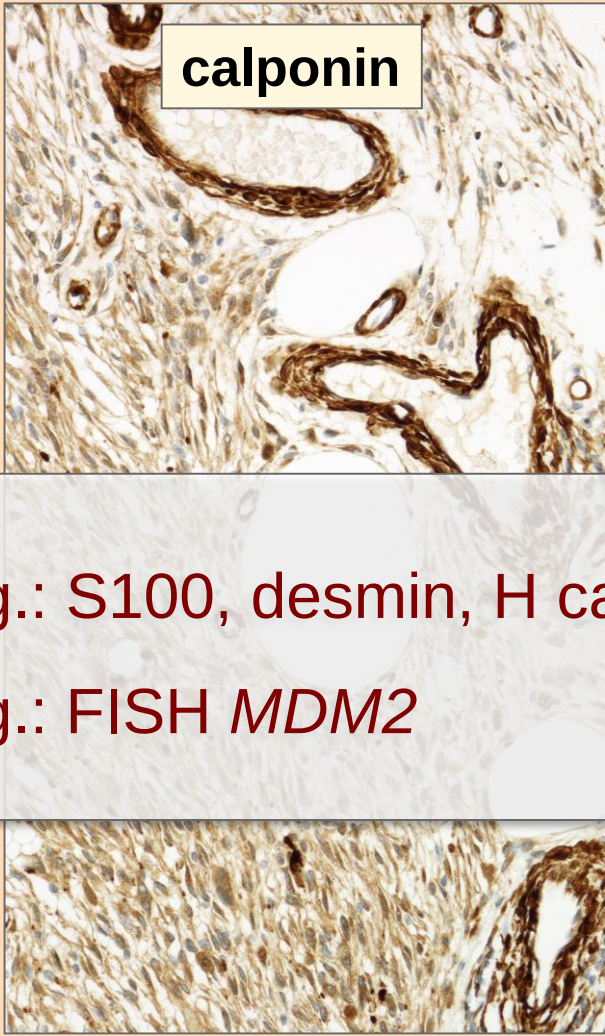

calponin



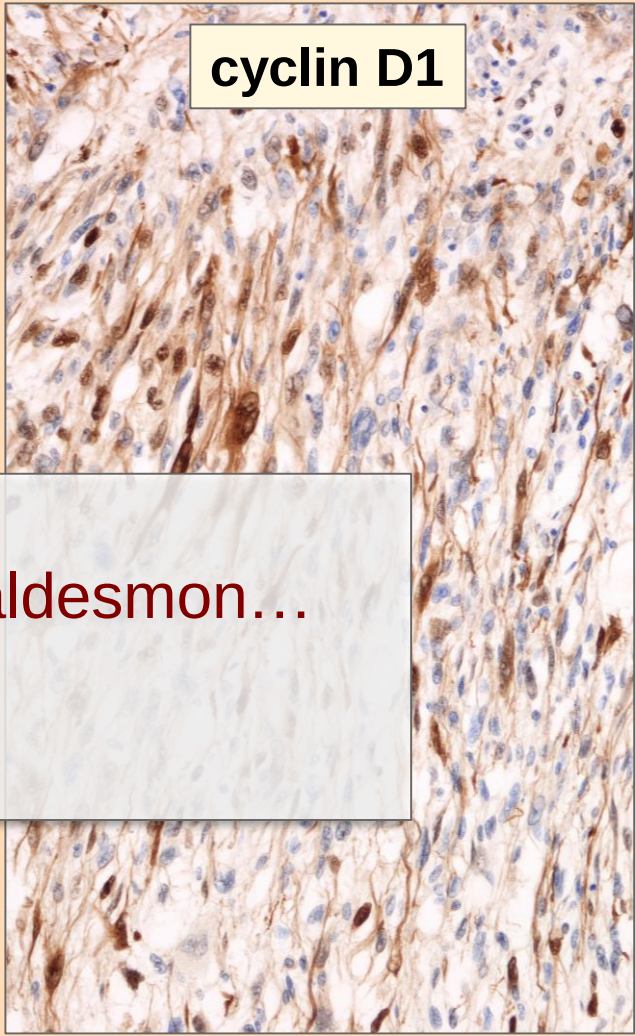

cyclin D1

- neg.: S100, desmin, H caldesmon...
- neg.: FISH *MDM2*



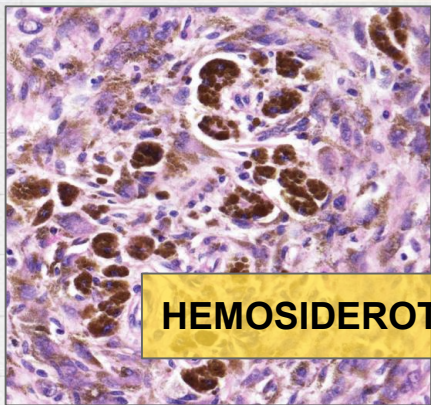

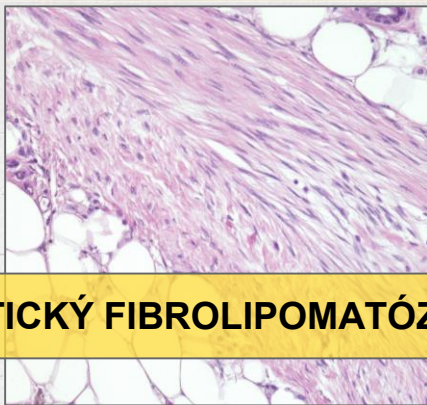

HEMOSIDEROTICKÝ FIBROLIPOMATÓZNÍ TU (HFLT)



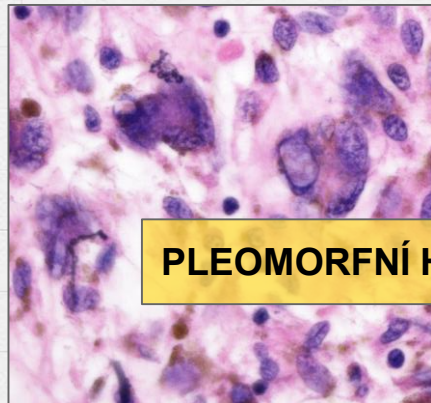

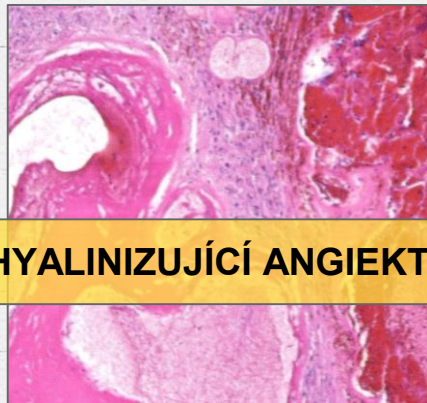

PLEOMORFNÍ HYALINIZUJÍCÍ ANGIEKTATICKÝ TU (PHAT)



HFLT

PHAT

MIFT



- X stejná lokalizace
- X podobná morfologie (přechodové formy)
- X přestavba *TGFRB3* a/nebo *MGAE5* genu (často v HFLT a PHAT, málokdy ale v MIFT)
- X ?? přestavba *BRAF* genu pouze v MIFT??

Děkuji za
pozornost!

